

INTERNATIONAL JOURNAL of SPINE SURGERY

Response Letter

Andrew L. Freeman, Joan E. Bechtold and David W. Polly

Int J Spine Surg 2023, 17 (1) 164-165

doi: <https://doi.org/10.14444/8361>

<https://www.ijssurgery.com/content/17/1/164>

This information is current as of May 5, 2025.

Email Alerts Receive free email-alerts when new articles cite this article. Sign up at:
<http://ijssurgery.com/alerts>

Response Letter

ANDREW L. FREEMAN, MS¹; JOAN E. BECHTOLD, PhD^{1,2}; AND DAVID W. POLLY, MD^{2,3}

¹Department of Biomedical Engineering, University of Minnesota, Minneapolis, MN, USA; ²Department of Orthopaedic Surgery, University of Minnesota, Minneapolis, MN, USA; ³Minneapolis Medical Research Foundation and Excelen Center for Bone & Joint Research and Education, Minneapolis, MN, USA

Keywords: sacroiliac joint, low back pain, fusion, range of motion

We thank Kampkuiper et al for their insightful comments. In general, we agree with their comments.

Placing the sacroiliac fusion devices so that they are fully contained within the bone with no neural impingement is the first constraint in construct design. Implant malposition is the most common reason for revision surgery with Cher et al¹ reporting it to be about 1%. This appears to have improved slightly from 2010 to

2014 (1%–0.9%). In a follow-up study, Cher et al² reported an overall revision rate of 3% for cases performed between 2015 to 2018. Out of 14,210 cases, 435 underwent revisions. Of these, 54% were for symptomatic implant malposition, which implies a 1.6% implant malposition rate.

The senior author has done all of his cases using intraoperative navigation. It is also routine to do a postimplant placement check scan prior to leaving the operating room. This began in 2010. Having done >270 primaries (average 2.8 implants per case) and >60 revision cases, there have been well over 1000 implants



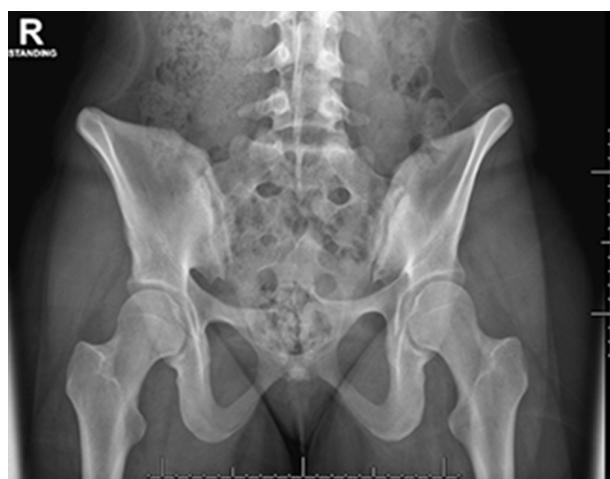

Figure 1. Dysmorphic sacrum as indicated by the upsloped sacral ala.



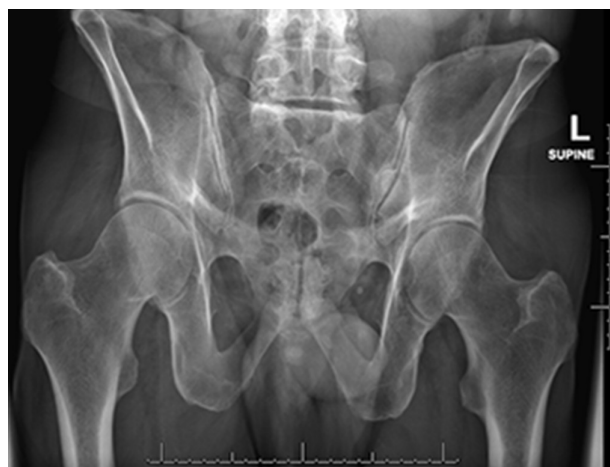

Figure 2. Normal morphology sacrum.

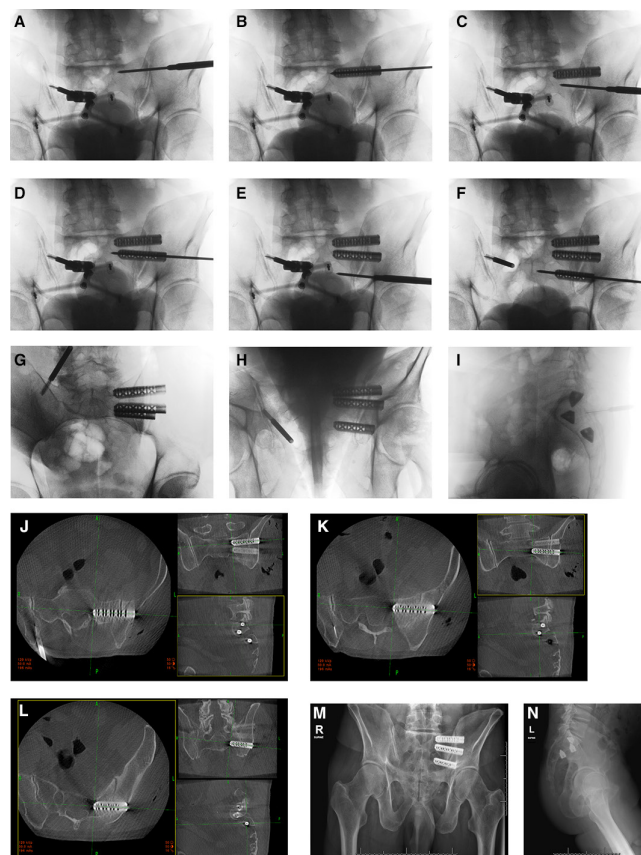

Figure 3. Intraoperative imaging and device placement with 2-dimensional and 3-dimensional imaging.

placed. Of those implants, 2 needed repositioning. This corresponds with the Kampkuiper et al's comments citing Cleveland.

The key to being able to achieve the desired implant placement is the individual bony anatomy. Women typically only have S1 and S2 articulations, whereas men typically have S1-S3 articulations. In addition, the rate of occurrence of dysmorphic sacra (Figure 1) is reported by Matson et al to be between 3.9% and 35.6% of the population.³

In normal morphology pelvis (Figure 2), it is the senior author's experience that the cephalad S1 implant is positioned parallel to the sacral ala (Figure 3). The caudal S1 implant is then angled parallel to the ventral sacral cortex. The S2 implant is then placed in what would be a through-and-through trajectory of the S2 corridor. This allows for inadvertent pin advancement without the risk of neural injury (Figure 3). We then routinely do 2-dimensional and 3-dimensional check images to ensure optimal placement. This case probably represents the maximum achievable between device angulation and distance. This is in agreement with the diagram and thoughts from Kampkuiper et al.

ACKNOWLEDGMENTS

The authors acknowledge SI Bone for donating the implants and financial support for the original study.

REFERENCES

1. Cher DJ, Reckling WC, Capobianco RA. Implant survivorship analysis after minimally invasive sacroiliac joint fusion using the ifuse implant system(®). *Med Devices (Auckl)*. 2015;8:485–492. doi:10.2147/MDER.S94885
2. Cher D, Wroe K, Reckling WC, Yerby S. Postmarket surveillance of 3D-printed implants for sacroiliac joint fusion. *Med Devices (Auckl)*. 2018;11:337–343. doi:10.2147/MDER.S180958
3. Matson DM, McCormick LM, Sembrano JN, Polly DW. Sacral dysmorphism and lumbosacral transitional vertebrae (LSTV) review. *Int J Spine Surg*. 2020;14(Suppl 1):14–19. doi:10.14444/6075

Funding: The authors received no financial support for the research, authorship, and/or publication of this letter.

Declaration of Conflicting Interests:

David Polly reports consulting for SI Bone and Globus Medical; royalties from SI Bone and Springer; and research support (paid to institutino) from Medtronic and Mizuho OSI. The remaining authors have nothing to report.

Corresponding Author: Andrew L. Freeman, Department of Biomedical Engineering, University of Minnesota, 700 10th Ave S #118, Minneapolis, MN 55415, USA; freem085@umn.edu

Published 01 February 2023

This manuscript is generously published free of charge by ISASS, the International Society for the Advancement of Spine Surgery. Copyright © 2023 ISASS. To see more or order reprints or permissions, see <http://ijssurgery.com>.